(Austin Publishing Group

## **Clinical Image**

## Ballonization of the Tibial Tunnel after an ACL Ligamentoplasty Using the Kenneth-Jones Technique

**Boussaidane M\*, Boukhriss J, Chafry B, Benchebba D and Boussouga M** Department of Traumatology and Orthopedics, Military

Hospital Mohammed V, Faculty of Medicine and Pharmacy of Rabat, University Mohammed V, Rabat, Morocco

\*Corresponding author: Boussaidane Mohammed, Department of Traumatology and Orthopedics, Military Hospital Mohammed V Rabat, Morocco

Received: November 08, 2021; Accepted: December 29, 2021; Published: January 05, 2022

## **Clinical Image**

We report the case of a 56-year-old patient who operated 20 years ago for anterior instability of the right knee, by ACL ligamentoplasty using the Kenneth-Jones technique, with two metal screws. With good clinical course.

The patient presented for the traumatology-orthopedic consultation after 20 years for mixed pain in the right knee, with reduced walking distance. The radiological assessment revealed (Figure 1).

Slightly anterior femoral tunnel with cystic formation, metal screw in place, ballonization of the tibial tunnel and phenomena of bone resorption and osteolysis; with the existence of a cyst and lack of filling of the tibial tunnel and the graft harvesting site (Patellar and tibialis).

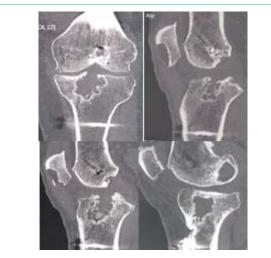

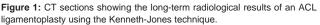

Citation: Boussaidane M, Boukhriss J, Chafry B, Benchebba D and Boussouga M. Ballonization of the Tibial Tunnel after an ACL Ligamentoplasty Using the Kenneth-Jones Technique. Austin Orthop. 2022; 6(1): 1018.