## **Clinical Image**

## Speckled Duodenum – A Rare Case of Pseudomelanosis Duodeni

Omar HA1\*, Siglin S2, Qazi B2 and Kavin H2

<sup>1</sup>Department of Medicine, Advocate Lutheran General Hospital, USA

<sup>2</sup>Division of Gastroenterology, Advocate Lutheran General Hospital, USA

\*Corresponding author: Hina Omar, Department of Medicine, Advocate Lutheran General Hospital, 1775 Dempster Street, Park Ridge, IL 60068, USA

**Received:** November 16, 2015; **Accepted:** September 19, 2016; **Published:** October 06, 2016

## **Clinical Image**

75-year-old ventilator-dependent female with chronic respiratory failure, stroke, gastrostomy tube and a mechanical aortic valve on coumadin presented with anemia secondary to melena. Esophagogastroduodenoscopy [1] performed didn't reveal the source of bleeding but showed an abnormal speckled brown pigmentation of the duodenal bulb extending down past the second portion (Figure 1). Duodenal biopsies showed chronic inflammation, foveolar metaplasia and Brunner's gland hyperplasia (Figure 2). Brown pigment in duodenal villous macrophages was negative for iron on Prussian blue stains.

Pseudomelanosis Duodeni (PD) [2] is a rare, benign condition described in 1976 by Bisordi and Kleinman. Endoscopically, it appears as discrete speckled brown or back areas of hyperpigmentation in the duodenal villi, usually in females aged >60 years. Cause is unknown. Histological manifestation is due to deposition of ferrous sulfide pigment in the lysosomes of mucosal macrophages within the lamina propria. PD is more common in patients, with chronic illnesses, as in our patient.

## References

- Siderits R, Hazra A, Mikhail N, Chiaffarano J, Lou W, Fyfe B. Endoscopically Identified Pseudomelanosis Duodeni: Striking Yet Harmless. Gastrointest Endosc. 2014; 80: 508-510.
- de Magalhães Costa MH, Fernandes Pegado Mda G, Vargas C, Castro ME, Madi K, Nunes T, et al. Pseudomelanosis duodeni associated with chronic renal failure. World J Gastroenterol. 2012; 18: 1414-1416.

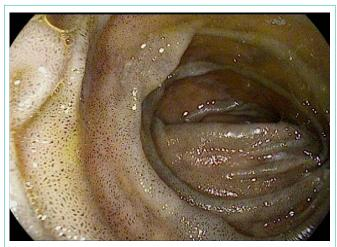

Figure 1: Speckled brown areas of hyperpigmentation in the proximal duodenum.

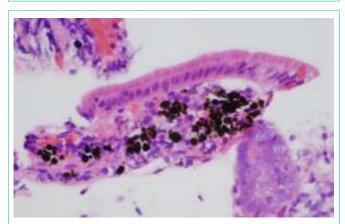

Figure 2: Hematoxylin and eosin stain illustrating macrophages laden with brown pigment in the lamina propria of duodenal mucosa.