## **Clinical Image**

# **Invasive Bilateral Pterygium with Two Heads: Report of A Case**

## Zeinebou Hmeimett<sup>\*</sup>; Menal Tabchi; Lalla Ouafa Cherkaoui

Department of Ophthalmology A, Specialty Hospital, IBN Sina University Hospital, Med V University, Morocco

### \*Corresponding author: Zeinebou Hmeimett

Department of Ophthalmology A, Specialty Hospital, IBN Sina University Hospital, Med V University, Morocco. Email: zeinebou\_h@yahoo.com

**Received:** February 07, 2024 **Accepted:** March 27, 2024 **Published:** April 03, 2024

### **Clinical Image**

25-year-old patient with no particular pathological history admitted for reduced quality of life due to almost permanent pain and redness. The ophthalmological examination reveals good visual acuity without correction, a bilateral pterygium in both eyes and the rest of the examination is unremarkable.

Pterygium is a leading cause of blindness and visual impairment. It is a generalized wedge-shaped fibrovascular lesion of epithelial tissue invading the cornea.

Pterygium usually occurs due to chronic sun exposure and develops at the nasal part of the cornea in 97. A rare type of pterygium is two-headed (temporal and nasal origins) and bilateral in shape, barely visible.

None of the multiple surgical techniques currently available is able to prevent recurrence. The adopted technique combining excision/tenonectomy-conjunctival deviation.

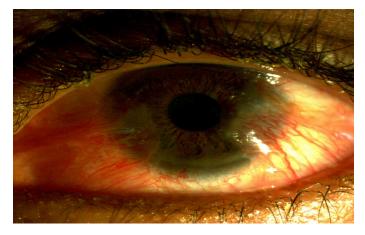

**Citation:** Hmeimett Z, Tabchi M, Cherkaoui LO. Invasive Bilateral Pterygium with Two Heads: Report of A Case. Austin Ophthalmol 2024; 8(2): 1061.