

## Clinical Image

## End Stage of Ogilvie Syndrome

Valentim M\*, Ramalho J, Almeida S and Gameiro A

Department of Internal Medicine, Hospital Distrital de Santarém, Portugal

**\*Corresponding author:** Valentim M, Avenida Bernardo Santareno, Santarém, Portugal**Received:** December 08, 2017; **Accepted:** February 02, 2018; **Published:** February 14, 2018

## Clinical Image

A 87-year-old female, with several episodes of bowel pseudo-obstruction in the last 4 years, with no apparent cause; was admitted to the emergency department for abdominal pain and distension for the last 2 days.

On presentation, temperature was 38.4°C and blood pressure 93/40 mmHg. The abdominal examination revealed: murmur abolished, voluminous distension and tympanic sound over all portions. Laboratory finding showed: hemoglobin 11.2 g/dL, leukocytosis  $41.5 \times 10^9/L$  with 96.7% neutrophilia and C-reactive protein 27.79 mg/dL; with the following abdominal X-Ray (Figure 1) and CT-scan (Figure 2).

In the first 24 hours a conservative management was decided: correct fluids and electrolytes, *Nil per os*, nasogastric and rectal tube suction, IV metoclopramide and IV Neostigmine, and after stabilization perform a Colonoscopic decompression of the colon.

Progressive deterioration of the clinical condition with multiple organ failure, dying 24 hours after admission.

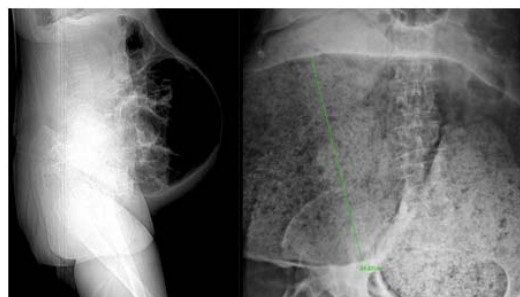

Figure 1:

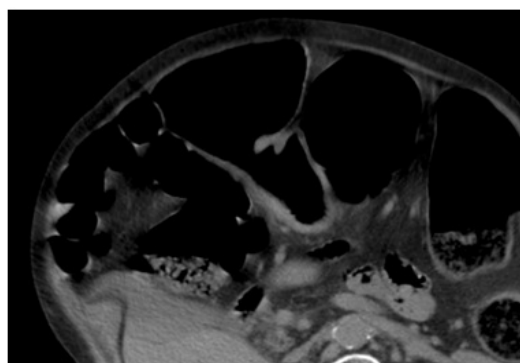

Figure 2: