

Clinical Image

Epulis Fissuratum

Belha JK^{1*}, Bagui M¹, Chbicheb S² and Sakout M¹¹Department of Dentistry, Military Hospital Mohammed V Rabat, Morocco²Department of Dentistry Faculty of Dental Medicine Rabat, Morocco***Corresponding author:** Bagui M, Department of Dentistry, Military Hospital Mohammed V, Hay Ryad BP 10100 Rabat, Morocco**Received:** September 20, 2021; **Accepted:** October 06, 2021; **Published:** October 13, 2021

Clinical Image

A 47-year-old patient with no history in her medical history presented to the department with unimaxillary edentulousness rehabilitated by an ill-fitting prosthesis. Intraoral, we note the presence of a sessile leaflet lesion characteristic of the “double lip” appearance in the maxillary mucosa. The treatment consisted of surgical excision of the lesion + mucoperiosteal sutures + tissue conditioning by the KER FITT + periodic checks + creation of a new prosthesis.

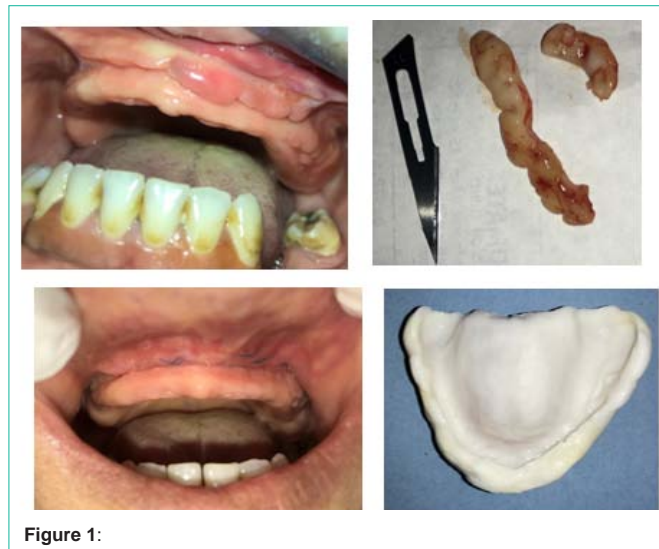

**Figure 1:**