Clinical Image

Radionuclide Imaging of Enfuvirtide Injection Sites Reactions in an Hiv-Infected Patient

Lanzafame M*, Ferrari A and Cucchetto G

Department of Medicine, Infectious Diseases Unit, University of Verona, Italy

***Corresponding author:** Lanzafame M, Department of Medicine, Infectious Disease Unit, University of Verona, G.B. Rossi University Hospital, Piazzale L.A. Scuro 11, Verona, Italy, Tel: +39 045 8128256; Fax: +39 045 8128257; Email: masino69@hotmail.com

Received: May 23, 2014; **Accepted:** May 26, 2014; **Published:** May 28, 2014

Keywords

HIV infection; HAART; Enfuvirtide; Side effects

Clinical Image

An HIV1-infected 60-year-old man underwent (18) F-FDG PET/CT scan after six cycles of chemotherapy for a diffuse large B cell lymphoma. He had been on a salvage antiretroviral regimen including didanosine, lamivudine, darunavir, ritonavir, etravirine and enfuvirtide for one year. Residual localisations of lymphoma were not detected but radionuclide imaging showed multiple subcutaneous hypermetabolic areas in shoulders and buttocks (arrows) and in the inferior abdomen due to local reactions to enfuvirtide injections.

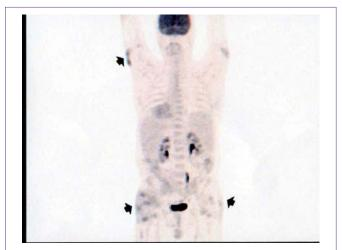

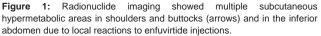

Citation: Lanzafame M, Ferrari A and Cucchetto G. Radionuclide Imaging of Enfuvirtide Injection Sites Reactions in an Hiv-Infected Patient. Austin J Infect Dis. 2014;1(1): 1.